Catatonia and Autoimmune Conditions in Children and Adolescents: Should We Consider a Therapeutic Challenge?

Vladimir Ferrafiat, MD,^{1,2} Marie Raffin, MD,¹ Kumaran Deiva, MD,³

Xavier Salle-Collemiche, MD,⁴ Anne Lepine, MD,⁵ Michel Spodenkiewicz, MD,¹ Isabelle Michelet, MD,⁶

Julien Haroche, MD, Zahir Amoura, MD, PhD, Priscille Gerardin, MD, PhD,

David Cohen, MD, PhD,^{1,8} and Angèle Consoli, MD, PhD^{1,9}

Abstract

Objective: Catatonia as a result of autoimmune conditions offers new therapeutic opportunities for patients that child and adolescent psychiatrists should consider. However, the diagnosis is sometimes challenging when an autoimmune signature is not identified. *Methods:* In this study, we aim to summarize seven cases from a 20-year series of 84 youths with catatonia, including three cases that represented a diagnostic challenge because of the absence of positive autoimmune testing.

Results: Immunosuppressive/modulatory treatment improved catatonic and psychotic features in all cases.

Conclusion: To facilitate treatment decision-making, we propose a causality assessment score and a treatment algorithm, which may help clinicians consider whether an autoimmune condition is associated with catatonia.

Keywords: catatonia, autoimmune condition, immunosuppressive treatment, acute psychotic episode, treatment algorithm

Introduction

ATATONIA IS A severe syndrome that comprises psychic and motor symptoms and may result in death (Dimitri et al. 2006; Cornic et al. 2009). Catatonia occurs in many different medical conditions (Consoli et al. 2012). Although the clinical presentation in the pediatric population is similar to the adult counterpart, catatonia differs regarding several factors: the sex ratio, that is, boys are more likely to experience catatonia than girls (Takaoka and Takata 2003); the underlying psychiatric disorder, that is, schizophrenia is the most common disorder in young individuals (Cohen et al. 2005); and a history of an autism spectrum disorder (ASD) is frequent (Wing and Shah 2000). The gender difference between adult and pediatric catatonia is likely due to the gender difference in comorbid psychiatric condition as both early onset schizophrenia and ASD are more common in boys. In adults, the most frequent underlying condition is mood disorder, which is more frequent in female (Northoff et al. 1990; Rosebush et al. 1990).

In addition, up to 20% of pediatric catatonias are secondary to a medical condition such as neurometabolic disorders (Wilson disease...) and genetic conditions (Huntington disease...) (Lahutte et al. 2008). This final point has crucial therapeutic implications (Consoli et al. 2012). Among medical conditions, autoimmune disorders can be treated with immunosuppressive treatments. Pediatric cases with catatonia have been successfully treated in systemic lupus erythematosus (SLE) (Lanham et al. 1985; Perisse et al. 2003; Marra et al. 2008), pediatric autoimmune neuropsychiatric disorders associated with streptococcus infections (PANDAS) (Elia et al. 2005: Kovacevic et al. 2015: Latimer et al. 2015), and anti-NMDA-receptor encephalitis (Florance et al. 2009; Schimmel et al. 2009), including malignant catatonia (Consoli et al. 2011; Wilson et al. 2013). In a recent study of 500 patients diagnosed with anti-NMDA-receptor encephalitis, 180 patients were younger than 18 years of age (Titulaer et al. 2012).

The presentation of anti-NMDAR encephalitis in children can be different from adults with a predominance of psychiatric symptoms,

¹Department of Child and Adolescent Psychiatry, Université Pierre et Marie Curie, Hôpital Pitié-Salpêtrière, AP-HP, Paris, France.

²Department of Child and Adolescent Psychiatry, Université de Rouen, Hôpital Charles Nicolle, AP-HR, Rouen, France.

³Department of Neuropediatrics, Université Paris XI, Hôpital Bicêtre, AP-HP, Paris, France.

⁴Departments of Child and Adolescent Psychiatry, Université de la Méditerranée, Hôpital St Marguerite, AP-HM, Marseille, France.

⁵Department of Neuropediatrics, Université de la Méditerranée, Hôpital La Timone, AP-HM, Marseille, France.

⁶Department of Pediatrics, Centre Hospitalier Universitaire (CHU) de Rouen, Rouen, France.

⁷Department of Internal Medicine, E3M Institute, Université Pierre et Marie Curie, Hôpital Pitié-Salpêtrière, AP-HR, Paris, France.

⁸CNRS UMR 7222, Institut des Systèmes Intelligents et Robotiques, Université Pierre et Marie Curie, Hôpital Pitié-Salpêtrière, AP-HP, Paris, France. ⁹Groupe de Recherche Clinique, Abord dimensionnel des épisodes psychotiques de l'enfant et de l'adolescent: implications génétiques, métaboliques et auto-immunes, Université Pierre et Marie Curie, Hôpital Pitié-Salpêtrière, AP-HP, Paris, France.

Funding: The funding agencies were not involved in the study design, collection, analysis and interpretation of data, writing of the article, and/or the decision to submit for publication.

including psychosis and catatonia (Dalmau et al. 2008; Armangue et al. 2013). In addition, Honnorat et al. (2013) described an aggressive form of dysimmune nonparaneoplastic limbic encephalitis in children associated with anti-Hu antibodies. Other antibodies, such as anti-VGKC-complex (LG11, CASPR2, and contactin-2), GlyR, D1R, D2R, AMPAR, GABA(B)R, anti-thyroperoxidase (TPO), anti-thyroglobulin (TG), and glutamic acid decarboxylase antibodies, are known for their pathologic roles in the development of encephalitis (Hacohen et al. 2013; Cox et al. 2015).

In this study, we aim to summarize all cases (N=7) of autoimmune catatonia from a 20-year series of young individuals with catatonia (N=84 to date) that we prospectively treated, including three cases that represented a diagnostic challenge because of the absence of positive autoimmune testing. Immunosuppressive/ modulatory treatment dramatically improved all cases. To facilitate treatment decisions, we introduced a causality assessment score (CAUS) that may help clinicians determine whether an autoimmune condition is associated with catatonia.

Materials and Methods

We examined seven children and adolescents who presented catatonia with or without direct evidence of an underlying autoimmune condition and were admitted to the Department of Child and Adolescent Psychiatry at University Hospital La Pitié-Salpêtrière between 1993 and 2013. The details regarding this prospective study are available in Consoli et al. (2012), specifically regarding the systematic identification of organic conditions in the context of pediatric catatonia. To assess whether a suspected organic condition may be considered a causal medical risk factor associated with catatonia, we calculated a CAUS, which follows the principals of adverse medical effect assessment with standardized methods (Naranjo et al. 1981; Begaud et al. 1985).

For each patient, we systematically searched for and scored the following five causality-support criteria on a three-point scale (0=absent; 1=moderate; 2=high): (1) the existence of similar cases in the literature; (2) the presence of clinical symptoms; (3) the

presence of biological symptoms; (4) the presence of other paraclinical symptoms; and (5) the response to a specific treatment related to the suspected medical condition (e.g., improvement of catatonia after antiepileptic medication in the case of seizures). The details of how to rate this score are described in Table 1. Three raters independently scored the cases. Interrater reliability (3 raters, 20 cases) was excellent (Intraclass correlation coefficient=0.95 [95% confidence interval: 0.86–0.99]). In Consoli et al. (2012), it appeared that scores ≥ 6 were likely associated with a medical condition.

Results

The mean age at admission of the seven patients (two boys, five girls) was 12.1 years (range: 6–17). All patients had an acute onset. The psychiatric diagnoses associated with catatonia were major depressive episode with psychotic features (N=3), manic episode (N=1), and childhood disintegrative disorder (*Diagnostic and Statistical Manual of Mental Disorders, Fourth Edition* [DSM-IV]) or ASD (DSM-5), with psychotic features (N=3). The mean CAUS was 8.3 (range: 6–10). The mean Catatonia Rating Scale (CRS) score (Bush et al. 1996) was 25 (range: 16–33). The underlying autoimmune conditions associated with catatonia are summarized in Table 2.

Three patients presented SLE, and one patient had anti-NMDAreceptor encephalitis. Two patients had no definitive evidence of autoimmune encephalitis, but did respond to plasma exchange (PE) and immunosuppressive treatment. One patient was finally classified as SLE because of positive antinuclear antibodies during followup. We decided to describe the last three cases as they were complex in their presentation and brought up the challenging question of what to do when there is no obvious proof of an autoimmune condition and no efficacy of the traditional therapeutics for catatonia.

Patient 1

A 7-year-old boy without a medical history and with a normal development presented with an acute onset of psychotic symptoms

		CAUS	
Item 1	The existence of similar cases in the literature	Have other similar cases been described and published in the medical literature?	0 = none 1 = few 2 = many
Item 2	The presence of clinical symptoms	Does the patient present any specific nonpsychiatric symptoms such as cutaneous (ex: butterfly rash), or ophthalmologic (ex: juvenile cataract), neurologic symptoms (cognitive regression, epilepsy), etc?	0 = none 1 = few 2 = many
Item 3	The presence of biological symptoms	Does the patient present any biological abnormalities (hematologic, thyroid blood test, antibodies, liver function, renal function)?	0 = none 1 = few 2 = many
Item 4	The presence of other paraclinical symptoms	Existence of (specific or unspecific) abnormalities on any other nonclinical and nonbiological test such as chest X-ray, CT, EEG, MRI, PET scan?	0 = none 1 = few 2 = many
Item 5	Response to a specific treatment related to the suspected medical condition	Does the patient improve clinically after receiving the treatment for the suspected disorder? For example, antiepileptic drugs in the case of a suspected epileptic encephalopathy.	0=no improvement 1=partial/mild improvement 2=total improvement
Total			0–10

TABLE 1. DETAILS OF HOW TO RATE THE CAUS

CAUS, causality assessment score; CT, computed tomography; EEG, electroencephalogram; MRI, magnetic resonance imaging; PET, positron emission tomography.

Diagnosis	Sex	Age	Catatonia characteristics	Psychiatric diagnosis	Clinical arguments	Biological arguments	Paraclinical arguments	Therapeutic arguments	CAUS
Encephalitis without etiology	Z	٢	Acute stuporous catatonia	Childhood disintegrative disorder (DSM-IV) or Autism Spectrum Disorder (DSM-5) with psychotic features	Cognitive impairment	None. Metabolic, genetic, immunologic explorations in blood and CSF: -	PET SCAN + MRI –	Efficiency of plasma exchange and immunosuppressive treatment	9
Encephalitis without etiology	Z	9	Acute stuporous catatonia	Childhood disintegrative disorder (DSM-IV) or Autism Spectrum Disorder (DSM-5) with psychotic features	Cognitive impairment	IgG in CSF	MRI – EEG –	Efficiency of immunosuppressive treatment	Γ
Systemic lupus erythematous	ц	15	Acute stuporous catatonia	MDE with psychotic features	Medical history of SLE	Anemia Combs: + antibodies: + (antinuclear, anti DNA, antinucleosome, anticar- diolipin, anti-SSA, anti- SM, and antiribosomal P)	None	Efficiency of plasma exchange and immunosuppressive treatment	∞
Systemic lupus erythematous	ц	15	Acute stuporous catatonia	MDE with psychotic features	Impaired general health with multiple systemic localization	Anemia, neutropenia, antibodies: + antinucleo- some, anti-RNP, anticar- diolipin, anti-Sm, complement decline	MRI + Scintigraphy + EEG +	Efficiency of plasma exchange and immunosuppressive treatment	10
Systemic lupus erythematous	ц	16	Acute stuporous catatonia	MDE with psychotic features	Medical history of SLE	Antinuclear antibodies +	MRI + Scintigraphy + EEG +	Efficiency of plasma exchange and immunosuppressive treatment	10
Systemic lupus erythematous	ц	6	Acute agitated/ stuporous catatonia	Childhood disintegrative disorder (DSM-1V) or Autism Spectrum Disorder (DSM-5) with psychotic features	Cognitive impairment	Anti-TPO, anti-TG antibodies + antinuclear antibodies (ANF) + CSF exploration	EEG – MRI +	Efficiency of plasma exchange and immunosuppressive treatment	∞
Anti-NMDA receptor encephalitis	ц	17	Acute malignant catatonia	Mania with psychotic features	Acute: stereotyped movements, ptosis, myosis, epilepsy, ataxia Post: frontal syndrome, memory	Anti-NMDA receptor antibodies: ++ in blood and CSF	EEG + PET SCAN +	Efficiency of plasma exchange and immunosuppressive treatment	6

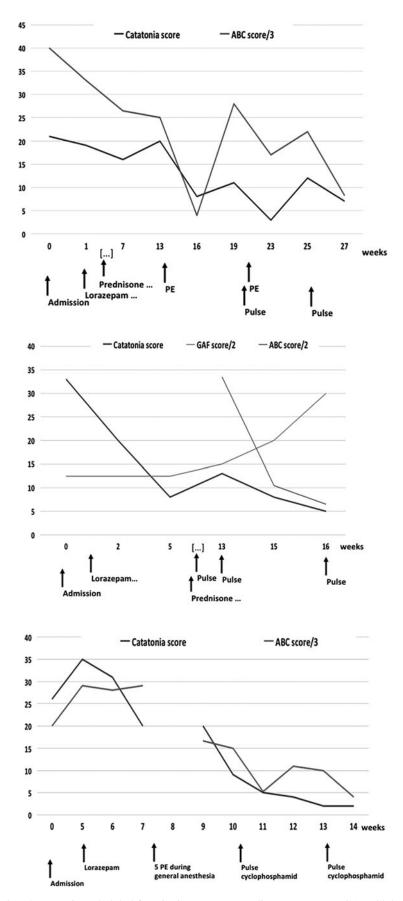

FIG. 1. Course of the patients' catatonia and global functioning scores according to treatment. GAF, Global Assessment Functioning; ABC, Aberrant Behavior Checklist. "..." after a treatment indicates that it was continued.

CATATONIA AND AUTOIMMUNE CONDITIONS IN YOUTH

(persecutory delusions and visual/auditory/tactile hallucinations) and catatonia (mutism, schizophasia, social withdrawal, echolalia, and psychomotor agitation). He was first hospitalized in a neuropediatric unit where risperidone (0.75 mg/day) was first used and then increased at 1.5 mg/day 1 month later. Risperidone had a positive effect on sleep disorders and anxiety, but did not improve psychotic symptoms. It was stopped after 2 months due to lack of efficacy and weight gain.

A cerebral ^[18F] fluorodésoxyglucose (FDG) positron emission tomography (PET) image indicated a severe hypometabolism that affected the bilateral intern temporal cortex and a mild hypometabolism in the bilateral intern prefrontal cortex, which was compatible with acute encephalitis. Intravenous immunoglobulin (2 g/ kg for 48 hours) was first administered, followed by a pulse of methylprednisolone (30 mg/kg/day) for 48 hours, 1 month after because of a lack of efficacy. A transient clinical improvement was observed, and he was subsequently treated with dexamethasone (18 mg/day) in conjunction with psychotropic treatment. At that time, different antipsychotics were administered. Aripiprazole (5 mg/day) was used during 2 months with no improvement on delusion and hallucinations. It was switched to haloperidol (5 mg/ day then 10 mg/day) during 1 month, without efficacy and with several side effects (dyskinesia and akathisia).

At some point, the question of using clozapine was raised, but aborted due to the unusual psychiatric presentation. Two months after the first PET scan, a control ^[18F] FDG PET scan indicated a normalization of most hypometabolisms with exceptions in the frontomesial regions (Fig. 2). He was then in a day care psychiatric hospital. Psychotic signs and agitation mildly improved; however, he exhibited dramatic cognitive regression during the subsequent 4 months.

He was then transferred to our department (week 0, Fig. 1a) to manage the behavioral disorders and continue the etiological explorations. All other explorations were negative, including standard blood tests, immunological blood tests (Antibodies: ANCA, anti-TPO, anti-TG, anti-DNA, anti-NMO, anti-endomysium, anti-transglutamase; Accessory salivary glands biopsy), metabolic explorations (neurometabolic and lysosomal disorders), genetic explorations (karyotype, Fluorescence *in situ* hybridization (FISH): *15q11-q13*, *22q11*, *22q13*, *17p11.2*), electroencephalogram (EEG), video-EEG, and brain imaging, including head computed tomography (CT) and magnetic resonance imaging (MRI; Supplementary Data; Supplementary Data are available online at www.liebertpub.com/cap). CSF explorations showed some abnormalities (protein=0.23 g/L, oligoclonal bands of immunoglobulin type G [IgG]), but search for brain antibodies (anti-NMDA, anti-Hu, anti-Yo) was negative.

A full body PET scan did not identify suspicious tumor process or other abnormalities. From week 1, he received high doses of benzodiazepines (lorazepam 4 mg/day). At admission, he scored 21 on the CRS, 122 on the Aberrant Behavior Checklist (ABC), 7 on the Clinical Global Impression scale (CGI), and 15 on the Global Assessment Functioning (GAF). The cognitive regression was impressive. The Kaufman Assessment Battery for Children scores indicated a developmental age range from 3 years and 6 months in the assembly of geometric figures to a maximum of 5 years and 10 months in story completion. At this time, it was not possible to use the Wechsler scale.

The dramatic cognitive regression, the persistence of psychotic features, the lack of response to a high dose of lorazepam, the PET scan abnormalities, and the early transient improvement with corticosteroids (started at week 2) suggested autoimmune conditions. Therefore, eight PEs were performed (four PEs at week 13 and four

PEs at week 22). Drastic improvements in psychosis and catatonia were observed as shown in Figure 1a. Antipsychotic drugs were terminated and only benzodiazepines (lorazepam 2.5 mg/day) were continued. A monthly pulse of cyclophosphamide (for 6 months) followed by mycophenolate mofetil was initiated (at week 20).

At the last follow-up (at 1 year), clinical improvement was still observed: no aberrant behaviors and psychotic or catatonic symptoms were apparent. However the mild cognitive improvement obtained after the use of immunosuppressive treatment needed to be maintained with speech therapy, special education, and occupational therapy. The Cognitive and language assessments indicated severe phonological deficits and syntactic impairments, as well as mild intellectual disability (Wechsler scale: Verbal Comprehension Index = 53; Perceptual Reasoning index = 54; and Processing Speed Index = 62).

Patient 2

Patient 2 was a 6-year-old boy. He was the product of a 37-week pregnancy that was complicated by gestational diabetes. He presented a language delay (first words at \sim 3 years old). He initiated a neuropediatric follow-up because of the language delay and gestational history and was referred to outpatient psychiatric consultations for anxiety, attention and academic difficulties at the age of 4. Language and psychomotor rehabilitation were initiated.

At the age of 6, the patient was admitted to our child psychiatric unit for an acute childhood disintegrative disorder with psychotic (visual and auditory hallucinations) and catatonic (negativism, catalepsy, social withdrawal, stereotypes, echolalia, verbigeration, and psychomotor excitement) features. He scored 33 on the CRS. The cognitive impairment was severe with a psychoeducational profile score that indicated a developmental age of 3 years and 3 months in fine motor skills, 2 years and 10 months in gross motor skills, 1 year and 10 months in receptive language, 1 year and 8 months in expressive language, and 3 years and 3 months in verbal cognition. The CGI score was 6 and the GAF score was 25. There was no vertical supranuclear ophthalmoplegia. Standard blood tests were negative.

The CSF explorations identified the presence of oligoclonal bands of IgG, but no specific antibodies (anti-NMDA, anti-Hu, anti-Yo) were identified. Extensive immunological (Antibodies: ANCA, anti-DNA, anti-TPO, anti-TG, anti-NMO, anti-endomysium, anti-transglutamase), genetic (karyotype, FISH: *15q11-q13, 22q11, 22q13, 17p11.2*), and metabolic (neurometabolic and lysosomal disorders) explorations were performed and were normal, as well as EEG, video-EEG, and brain MRI (Supplementary Data). The treatment comprised benzodiazepines (Lorazepam 3 mg/day) and immunosuppressive drugs with corticosteroids and pulse methyl-prednisolone followed by oral prednisolone. No antipsychotic was used. Catatonic symptoms, behavior, and psychotic features dramatically improved with this regimen (Fig. 1b).

Regarding cognitive impairment, the improvement was not significant as the second PEP score (after 3 months) was the same in three fields and exhibited an increase in developmental age in the last two fields (a gross motor skills increase of 4 months and a receptive language increase of 3 months). After 2 months, his clinical presentation regarding catatonia and psychotic features was stable, although the cognitive improvement remained mild, and the IgG in the CSF continued to decrease.

Patient 3

Patient 3 is a 9-year-old girl with a normal development and in her usual state of good health, before being admitted to the pediatric

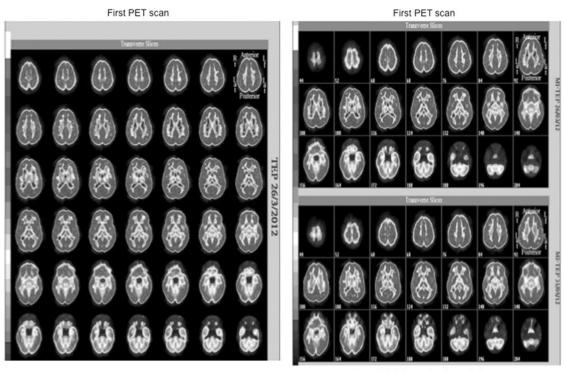

Second PET scan (at 2 months)

FIG. 2. ^[18F]FDG positron emission tomography (PET) scan course in patient 1. The first PET scan (left) indicated a severe hypometabolism that affected the bilateral intern temporal cortex and a mild hypometabolism in the bilateral intern prefrontal cortex. The second PET scan (2 months later) indicated a normalization of the hypometabolism in the prefrontal cortex, an improvement of the metabolism in the temporal cortex, a significant improvement in the bilateral anterior medial temporal metabolism, and a moderate worsening of the discrete hypometabolism previously described in the frontomesial regions, which also affected the bilateral orbital regions. FDG, fluorodesoxyglucose.

emergency department for an acute onset of psychotic symptoms (mystic/persecutory delusions and visual hallucinations) and catatonia (mutism, negativism, refusal to eat, echolalia, social withdrawal, and echopraxy). She scored 26 on the CRS and 60 on the ABC. A mild cognitive impairment was observed, which was predominately in language and memory.

She was transferred to a pediatric unit, where the standard blood tests, the first immunological blood tests (Antibodies: ANF, anti-TPO, anti-TG, anti-DNA, anti-Ro, anti-La, anti-Sm, anti-nRNP, anti-Scl-70, anti-dsDNA, anti-histone, antibodies to nuclear pore complexes, anti-centromere, anti-sp100, anti-NMO, anti-endomysium, and anti-transglutamase), CSF explorations (protein = 0.17 g/L; Antibodies: anti-NMDA, anti-Hu, anti-Yo, anti-mGlur5, anti-NMO, anti-TPO, anti-TG; search for neurotropic viruses through PCR: Varicella-Zoster Virus, Cytomegalovirus, Epstein-Barr Virus, HHV6, Parvovirus B 19, Enterovirus, Adenovirus, TPHA, VDRL), and EEG were negative (Supplementary Data).

As a result of behavioral issues, she was transferred to a child and adolescent psychiatric intensive care unit. Originally, the cerebral MRI was considered normal; however, a second reading 1 month later identified multiple nonspecific signal abnormalities (Fig. 3). The metabolic (neurometabolic and lysosomal disorders) and genetic (karyotype, FISH: *15q11-q13*, *22q11*, *22q13*, *17p11.2*) explorations were also normal. The immunologic tests indicated positive anti-TPO, anti-TG antibodies, and anti-nuclear antibodies 1 month later on a second test; however, the remaining variables were negative (Supplementary Data).

At first, the treatment comprised an antipsychotic (risperidone 1.5 mg/day, increased to 2.5 mg/day over 1 month) and benzodiaz-

epines (lorazepam 3.5 mg/day). As the catatonia worsened, the antipsychotic drug was terminated, and lorazepam was maintained and increased at 4.5 mg/day, which enabled an improvement of the catatonic symptoms (Fig. 1c). Although there was insufficient clinical evidence to confirm a diagnosis of an SLE, the multidisciplinary staff thought it was legitimate to consider an autoimmune condition and therefore to initiate aggressive immunosuppressive treatments; this decision was based on this atypical psychiatric presentation, its severity, the cognitive impairment, the prognosis, and the recent increasing titer of anti-TPO, antinuclear, and anti-TG antibodies.

The patient received five PEs during 1 week under general anesthesia, followed by monthly pulses of cyclophosphamide. The PE improved both the ABC and CRS scores, which continued to decrease after the first pulse of cyclophosphamide. Hence, these treatments showed and provided major improvements on catatonic and psychotic symptoms (Fig. 1c). We identified a slight relapse at the end of the first month, which triggered an earlier initiation of the second pulse. To date, the patient is stable regarding catatonia and psychotic and behavioral symptoms. She is waiting for her third pulse of cyclophosphamide and benzodiazepines (4.5 mg/day) to be continued. Thus far, there have been no relapses or tolerance issues. Regarding the cognitive impairment, she showed partial improvement: her language and lack of words have improved; however, she continues to exhibit a lack of short-term memory.

Discussion

Current evidence has reduced the controversies regarding the high rates of medical conditions associated with childhood and

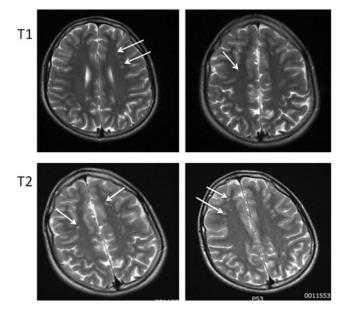

FIG. 3. Magnetic resonance imaging in patient 3. Multiple nonspecific signal abnormalities were identified, including bilateral frontoparietal hyposignals of the white matter in the T1- and T2-weighted sequences (blue arrow).

adolescent catatonia (Lahutte et al. 2008). Of all causal medical conditions, autoimmune encephalitis has a legitimate role as a therapeutic option exists that is dramatically different and can offer patients amazing opportunities (Schimmel et al. 2009; Consoli et al. 2011, 2012). In these cases, catatonia appears to have an acute onset

(sometimes following a brief period of nonspecific symptoms) and a stuporous type with a potential switch with the excited subtype (Consoli et al. 2012). Catatonia is also likely associated with striking psychiatric features that suggest encephalitis, including delirium, severe and invasive hallucination phenomena (visual, auditory, tactile), and cognitive impairment and regression. Neurological signs should be assessed (e.g., seizures, abnormal movements), but may be absent.

In our three cases, we observed major improvements on catatonic and psychotic features, quickly after the initiation of aggressive immunosuppressive treatments (corticoids, PE...). However the cognitive signs were severe, and even after several months of treatment, the patients continued to exhibit cognitive impairment, mainly in memory and language fields (Finke et al. 2012) because of the neurological sequelae of encephalitis. Therefore, cognitive profiles must be monitored and checked often throughout the follow-up.

The three cases detailed in this study represent a real therapeutic challenge. From recent studies (see Introduction section), it appears genuine and important to identify autoimmune dysfunction by screening the CSF for antibodies, such as anti-NMDA-R, anti-Yo, and anti-Hu, through lumbar puncture because the levels of antibodies in the CSF appear to correlate better with symptom outcome compared with the serum (Dalmau et al. 2011; Gresa-Arribas et al. 2014; Chang et al. 2015). However, antibodies can be identified in the CSF months later (Dalmau et al. 2008) or can remain negative (Hacohen et al. 2013).

We developed the CAUS score to provide evidence that medical conditions could be causal in cases with catatonic syndrome. Among the five criteria, the response to cause-targeted therapy is crucial. In cases of an absence of biological evidence for an

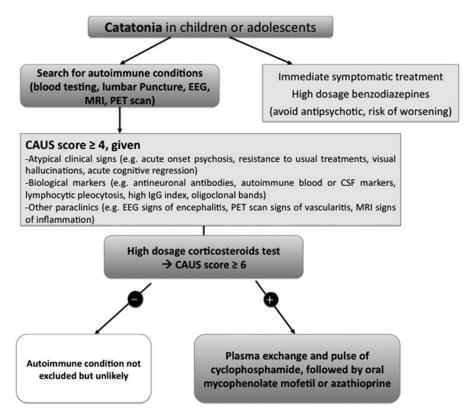

FIG. 4. Diagnostic and therapeutic algorithm for children and adolescents with catatonia. All treatment decisions are made through a multidisciplinary staff: neuropediatricians, internal medicine specialists, radiologists, child and adolescents psychiatrists.

underlying autoimmune condition, such as in patients 1 and 3, we propose to consider whether a presumptive immunosuppressive treatment would be efficient before considering electroconvulsive therapy (ECT) in very young patients (Consoli et al. 2010).

When the serum is negative for the antibody tests that are currently available, the suspicion of an immune-mediated central nervous system disorder can be based on the clinical characteristics that previously described the negative results for other catatonia causal conditions and the resistance to high doses of benzodiazepines. The secondary effects of antipsychotics (e.g., malignant catatonia) (Cohen et al. 2005; Consoli et al. 2012) are also another argument for the treatment of these patients with immunosuppressive drugs.

The CAUS score appears to be an interesting tool to evaluate the probability of an underlying condition for clinicians who deal with these tricky situations and question the risk of a treatment delay. The CAUS score is not validated yet due to the low number of patients with catatonia to perform proper statistics. As the current case series is small, we are gathering new cases within a multisite consortium interested in rare diseases to validate this diagnosis tool. It will be the subject of a future collaborative study in which we will group together cases of catatonia associated or not with medical condition and use receiver operating characteristic (ROC) analysis to assess which threshold produces the best area under the curve when classifying catatonia associated with medical conditions versus catatonia without medical condition.

In the current cases, although the literature remains limited, clinical improvement regarding catatonia and psychotic symptoms appeared to be strongly time related to immunotherapy. This finding suggests that a reduction in circulating antibodies can be an effective intervention even in patients with a long history (e.g., Agrawal et al. 2010); however, the long-term cognitive prognosis likely depends on how early and aggressive the treatment is initiated (Finke et al. 2012). This may explain the frequent cognitive sequels found in our series.

Immunosuppressive treatments were defined after multidisciplinary meetings of psychiatrists and internists specialized in lupus and autoimmune disease management. Schematically, firstline therapy was based on high-dose steroids (mainly prednisone 1 mg/kg) often initiated with three intravenous pulses of methylprednisolone to get an earlier onset of response (patients 1, 2, and 3). Because these "first-line" treatments fail in 30%–40% of the patients (Armangue et al. 2012) and there is an increasing number of reports showing that rituximab is effective, this drug is increasingly being used in combination with intravenous immunoglobulin and steroids, or after first-line immunotherapies (Ishiura et al. 2008; Luca et al. 2011; Frankovich et al. 2015).

Therefore treatments like rituximab and cyclophosphamide represent a second line of treatment. Rituximab and cyclophosphamide, alone or combined, are often effective in adults; however, because of the potential adverse effects of cyclophosphamide (infections, malignancies, infertility, and premature gonadal failure), most pediatricians only use cyclophosphamide when the first-line treatments fail (Kashyape et al. 2012; Titulaer et al. 2013). However, on the other hand, the cognitive prognosis is known to be uncertain and time related to the initiation of the immunosuppressive treatment. For example, early treatment of NMDA encephalitis in children results in a better general outcome (Byrne et al. 2015).

Hence in case of failure or aggressive disease, immunosuppressive drugs, mainly intravenous cyclophosphamide, were added (patients 1 and 3) (Ishiura et al. 2008). In catatonic presentation, we have shown the effectiveness of plasmatic exchanges (Marra et al. 2008). In case of severe catatonia, PE can be immediately initiated with cortico-

steroids even at a very young age. Intravenous immunoglobulins have been proposed in cases of neurological damage due to lupus (patient 1). The use of intravenous immunoglobulins does not present a risk of triggering immunosuppression, therefore it is safer than other aggressive treatments, but the efficacy has not been proved yet.

Figure 4 represents the diagnostic and therapeutic protocol we used for these cases (including the ones without clear autoimmune evidence). This algorithm is a preliminary proposal that should help physicians who encounter children and adolescents with catatonia arguing for the autoimmune condition. Its limit is due to the limited number of cases described so far. However, it seems interesting to share this multidisciplinary protocol, which resulted in positive outcomes in our patients.

Conclusion

Catatonia in children and adolescents is characterized by a high frequency of organic conditions. Autoimmune conditions represent a diagnostic and therapeutic challenge because treatments are drastically efficient on catatonic and other acute psychiatric symptoms and the timing of treatment initiation can limit neurological and cognitive sequels. We emphasize the importance and need to ensure an early diagnosis of the underlying autoimmune condition by the identification of antibodies in CSF. In cases similar to these presented in this study, in which no evidence of an autoimmune disorder is identified, the early and aggressive use of immunosuppressive or immunomodulatory treatment, including PE, is worth considering as a therapeutic option.

Acknowledgment

The authors thank all the patients and their families for participating.

Author Contributions

Study concept and design: V.F., M.R., D.C., A.C. Acquisition of data: V.F., M.R., K.D., X.S.C., A.L., M.S., J.H., Z.A., P.G., A.C. Interpretation of data: V.F., M.R., K.D., X.S.C., A.L., M.S., J.H., Z.A., P.G., D.C., A.C. Drafting the article: V.F., M.R., D.C., A.C. Critical revision of the article for important intellectual content: Z.A., D.C., A.C. Final draft: All authors.

Disclosures

Dr. David Cohen reported past consultation for or the receipt of honoraria from Schering-Plough, Bristol-Myers-Squibb, Otsuka, Shire, Lundbeck, Janssen, Sanofi-Aventis, and IntegraGen. Dr. Angèle Consoli reported receiving travel support from BMS. Dr. Julien Haroche received honoraria from Glaxo Smith Kline for counseling on targeted treatments of patients with histiocytosis. No other authors reported financial disclosure or conflicts of interest.

References

- Agrawal S, Vincent A, Jacobson L, Milford D, Gupta R, Wassmer E: Successful treatment of antiN-methyl-d-aspartate receptor limbic encephalitis in a 22-month old child with plasmapheresis and pharmacological immunomodulation. Arch Dis Child 95:312, 2010.
- Armangue T, Petit-Pedrol M, Dalmau, J: Autoimmune encephalitis in children. J Child Neurol 27:1460–1469. 2012.
- Armangue T, Titulaer MJ, Malaga I, Bataller L, Gabilondo I, Graus F, Dalmau J: Pediatric anti-N-methyl-D-aspartate receptor encephalitisclinical analysis and novel findings in a series of 20 patients. J Pediatr 162:850–856.e2, 2013.

- Begaud B, Evreux JC, Jouglard J, Lagier G: Imputation of the unexpected or toxic effects of drugs. Actualization of the method used in France. Therapie 40:111–118, 1985.
- Bush G, Fink M, Petrides G, Dowling F, Francis A: Catatonia. I. Rating scale and standardized examination. Acta Psychiatr Scand 93:129–136, 1996.
- Byrne S, Walsh C, Hacohen Y, Muscal E, Jankovic J, Stocco A, Dale RC, Vincent A, Lim M, King M: Earlier treatment of NMDAR antibody encephalitis in children results in a better outcome. Neurol Neuroimmunol Neuroinflamm. 2:e130, 2015.
- Chang K, Frankovich J, Cooperstock M, Cunningham MW, Latimer ME, Murphy TK, Pasternack M, Thienemann M, Williams K, Walter J, Swedo SE: Clinical evaluation of youth with pediatric acute-onset neuropsychiatric syndrome (PANS): Recommendations from the 2013 PANS consensus conference. J Child Adolesc Psychopharmacol 25:3–13, 2015.
- Cohen D, Nicolas JD, Flament MF, Perisse D, Dubos PF, Bonnot O, Speranza M, Graindorge C, Tordjman S, Mazet P: Clinical relevance of chronic catatonic schizophrenia in children and adolescents: Evidence from a prospective naturalistic study. Schizophr Res 76:301–308, 2005.
- Consoli A, Benmiloud M, Wachtel L, Dhossche D, Cohen D, Bonnot O: Electroconvulsive therapy in adolescents with the catatonia syndrome: Efficacy and ethics. J ECT 26:259–265, 2010.
- Consoli A, Raffin M, Laurent C, Bodeau N, Campion D, Amoura Z, Sedel F, An-Gourfinkel I, Bonnot O, Cohen D: Medical and developmental risk factors of catatonia in children and adolescents: A prospective case-control study. Schizophr Res 137:151–158, 2012.
- Consoli A, Ronen K, An-Gourfinkel I, Barbeau M, Marra D, Costedoat-Chalumeau N, Montefiore D, Maksud P, Bonnot O, Didelot A, Amoura Z, Vidailhet M, Cohen D: Malignant catatonia due to anti-NMDA-receptor encephalitis in a 17-year-old girl: Case report. Child Adolesc Psychiatry Ment Health 5:15, 2011.
- Cornic F, Consoli A, Tanguy ML, Bonnot O, Perisse D, Tordjman S, Laurent C, Cohen D: Association of adolescent catatonia with increased mortality and morbidity: Evidence from a prospective follow-up study. Schizophr Res 113:233–240, 2009.
- Cox CJ, Zuccolo AJ, Edwards EV, Mascaro-Blanco A, Alvarez K, Stoner J, Chang K, Cunningham MW: Antineuronal antibodies in a heterogeneous group of youth and young adults with tics and obsessive-compulsive disorder. J Child Adolesc Psychopharmacol 25:76–85, 2015.
- Dalmau J, Gleichman AJ, Hughes EG, Rossi JE, Peng X, Lai M, Dessain SK, Rosenfeld MR, Balice-Gordon R, Lynch DR: Anti-NMDA-receptor encephalitis: Case series and analysis of the effects of antibodies. Lancet Neurol 7:1091–1098, 2008.
- Dalmau J, Lancaster E, Martinez-Hernandez E, Rosenfeld MR, Balice-Gordon R: Clinical experience and laboratory investigations in patients with anti-NMDAR encephalitis. Lancet Neurol 10:63–74, 2011.
- Dimitri D, Jehel L, Durr A, Levy-Soussan M, Andreux V, Laplanche JL, Fossati P, Cohen D: Fatal familial insomnia presenting as psychosis in an 18-year-old man. Neurology 67:363–364, 2006.
- Elia J, Dell ML, Friedman DF, Zimmerman RA, Balamuth N, Ahmed AA, Pati S: PANDAS with catatonia: A case report: Therapeutic response to lorazepam and plasmapheresis. J Am Acad Child Adolesc Psychiatry 44:1145–1150, 2005.
- Finke C, Kopp UA, Pruss H, Dalmau J, Wandinger KP, Ploner CJ: Cognitive deficits following anti-NMDA receptor encephalitis. J Neurol Neurosurg Psychiatry 83:195–198, 2012.
- Florance NR, Davis RL, Lam C, Szperka C, Zhou L, Ahmad S, Campen CJ, Moss H, Peter N, Gleichman AJ, Glaser CA, Lynch DR, Rosenfeld MR, Dalmau J: Anti-N-methyl-D-aspartate receptor (NMDAR) encephalitis in children and adolescents. Ann Neurol 66:11–18, 2009.

- Frankovich J, Thienemann M, Rana S, Chang K: Five youth with pediatric acute-onset neuropsychiatric syndrome of differing etiologies. J Child Adolesc Psychopharmacol 25:31–37, 2015.
- Gresa-Arribas N, Titulaer MJ, Torrents A, Aguilar E, McCracken L, Leypoldt F, Gleichman AJ, Balice-Gordon R, Rosenfeld MR, Lynch D, Graus F, Dalmau J: Antibody titres at diagnosis and during follow-up of anti-NMDA receptor encephalitis: A retrospective study. Lancet Neurol 13:167–177, 2014.
- Hacohen Y, Wright S, Waters P, Agrawal S, Carr L, Cross H, De Sousa C, Devile C, Fallon P, Gupta R, Hedderly T, Hughes E, Kerr T, Lascelles K, Lin JP, Philip S, Pohl K, Prabahkar P, Smith M, Williams R, Clarke A, Hemingway C, Wassmer E, Vincent A, Lim MJ: Paediatric autoimmune encephalopathies: Clinical features, laboratory investigations and outcomes in patients with or without antibodies to known central nervous system autoantigens. J Neurol Neurosurg Psychiatry 84:748–755, 2013.
- Honnorat J, Didelot A, Karantoni E, Ville D, Ducray F, Lambert L, Deiva K, Garcia M, Pichit P, Cavillon G, Rogemond V, DeLattre JY, Tardieu M: Autoimmune limbic encephalopathy and anti-Hu antibodies in children without cancer. Neurology 80:2226–2232, 2013.
- Ishiura H, Matsuda S, Higashihara M, Hasegawa M, Hida A, Hanajima R, Yamamoto T, Shimizu J, Dalmau J, Tsuji S: Response of anti-NMDA receptor encephalitis without tumor to immunotherapy including rituximab. Neurology 71:1921–1923, 2008.
- Kashyape P, Taylor E, Ng J, Krishnakumar D, Kirkham F, Whitney A: Successful treatment of two paediatric cases of anti-NMDA receptor encephalitis with cyclophosphamide: The need for early aggressive immunotherapy in tumour negative paediatric patients. Eur J Paediatr Neurol 16:74–78, 2012.
- Kovacevic M, Grant P, Swedo SE: Use of intravenous immunoglobulin in the treatment of twelve youths with pediatric autoimmune neuropsychiatric disorders associated with streptococcal infections. J Child Adolesc Psychopharmacol 25:65–69, 2015.
- Lahutte B, Cornic F, Bonnot O, Consoli A, An-Gourfinkel I, Amoura Z, Sedel F, Cohen D: Multidisciplinary approach of organic catatonia in children and adolescents may improve treatment decision making. Prog Neuropsychopharmacol Biol Psychiatry 32:1393– 1398, 2008.
- Lanham JG, Brown MM, Hughes GR: Cerebral systemic lupus erythematosus presenting with catatonia. Postgrad Med J 61:329–330, 1985.
- Latimer ME, L'Etoile N, Seidlitz J, Swedo SE: Therapeutic plasma apheresis as a treatment for 35 severely ill children and adolescents with pediatric autoimmune neuropsychiatric disorders associated with streptococcal infections. J Child Adolesc Psychopharmacol 25:70–75, 2015.
- Luca N, Daengsuwan T, Dalmau J, Jones K, deVeber G, Kobayashi J, Laxer RM, Benseler SM: Anti-N-methyl-D-aspartate receptor encephalitis: A newly recognized inflammatory brain disease in children. Arthritis Rheum 63:2516–2522, 2011.
- Marra D, Amoura Z, Soussan N, Haroche J, Consoli A, Ghillami-Dalbin P, Diemert MC, Musset L, Piette JC, Cohen D: Plasma exchange in patients with stuporous catatonia and systemic lupus erythematosus. Psychother Psychosom 77:195–196, 2008.
- Naranjo CA, Busto U, Sellers EM, Sandor P, Ruiz I, Roberts EA, Janecek E, Domecq C, Greenblatt DJ: A method for estimating the probability of adverse drug reactions. Clin Pharmacol Ther 30: 239–245, 1981.
- Northoff G, Koch A, Wenke J, Eckert J, Bfker H, Pflug B, Bogerts B: Catatonia as a psychomotor syndrome: A rating scale and extrapyramidal motor symptoms. Mov Disord 14:404–416, 1990.
- Perisse D, Amoura Z, Cohen D, Saintigny P, Mekhloufi F, Mazet P, Piette JC: Case study: Effectiveness of plasma exchange in an

adolescent with systemic lupus erythematosus and catatonia. J Am Acad Child Adolesc Psychiatry 42:497–499, 2003.

- Rosebush PI, Hildebrand AM, Furlong BG, Mazurek MF: Catatonic syndrome in a general psychiatric population: Frequency, clinical presentation, and response to lorazepam. J Clin Psychiatry 51:357– 362, 1990.
- Schimmel M, Bien CG, Vincent A, Schenk W, Penzien J: Successful treatment of anti-N-methyl-D-aspartate receptor encephalitis presenting with catatonia. Arch Dis Child 94:314–316, 2009.
- Takaoka K, Takata T: Catatonia in childhood and adolescence. Psychiatry Clin Neurosci 57:129–137, 2003.
- Titulaer MJ, McCracken L, Gabilondo I: Clinical features, treatment and outcome of 500 patients with anti-NMDA receptor encephalitis. Neurology 78 (Suppl. PL01.001), 2012.
- Titulaer MJ, McCracken L, Gabilondo I, Armangue T, Glaser C, Iizuka T, Honig LS, Benseler SM, Kawachi I, Martinez-Hernandez E, Aguilar E, Gresa-Arribas N, Ryan-Florance N, Torrents A, Saiz A, Rosenfeld MR, Balice-Gordon R, Graus F, Dalmau J: Treatment and prognostic factors for long-term outcome in patients with anti-

NMDA receptor encephalitis: An observational cohort study. Lancet Neurol 12:157–165, 2013.

- Wilson JE, Shuster J, Fuchs C: Anti-NMDA receptor encephalitis in a 14-year-old female presenting as malignant Catatonia: Medical and psychiatric approach to treatment. Psychosomatics 54:585–589, 2013.
- Wing L, Shah A: Catatonia in autistic spectrum disorders. Br J Psychiatry 176:357–362, 2000.

Address correspondence to: Vladimir Ferrafiat, MD Department of Child and Adolescent Psychiatry Université Pierre et Marie Curie Hôpital Pitié-Salpêtrière, AP-HP 47-83, boulevard de l'Hôpital Paris 75013 France

E-mail: vferrafiat@gmail.com